## Traumatic Injury with Necrosis Caroline Fife, MD

## Post Surgery

## After 2 Weeks of OxyBand





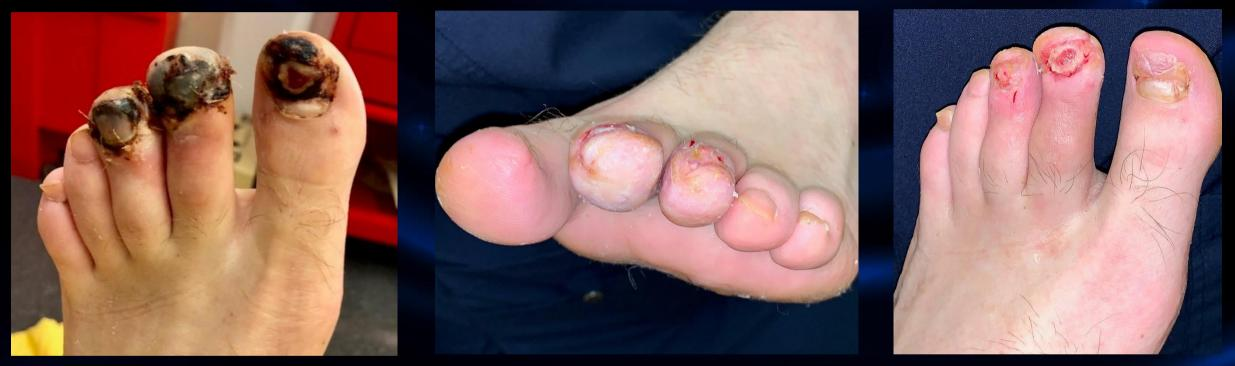

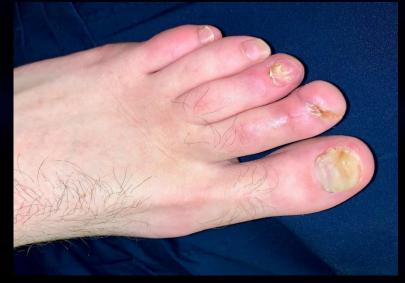

## Injury Healed with OxyBand

OxyBand Confidential Presentation, www.oxyband.com/ 415 302 9713